Total Distal Radioulnar Joint Arthroplasty for Paget's Disease of Bone

Patrick H. Mullett, BS¹ Joost Willems, MD² Thomas J. Christensen, MD³

J Wrist Surg

Address for correspondence Patrick H. Mullett, BS, MSIV, Office of Medical Research, University of Nevada, Reno School of Medicine, 2195 Canyon Mesa Ct, Reno, NV 89523 (e-mail: pmullett@med.unr.edu).

Abstract

Background Distal radioulnar joint (DRUJ) and ulnocarpal pathology, such as ulnocarpal impaction, are relatively common causes of ulnar-sided wrist pain. We herein report a rare case of ulnocarpal impaction and DRUJ arthropathy due to Paget's disease of bone (PDB) in the ulna.

Case Description A 65-year-old, right-hand-dominant male was diagnosed with right-sided ulnocarpal impaction secondary to PDB. While diagnosing the cause of this patient's ulnar wrist pain was relatively straightforward, the management of his pain and symptoms was less so. After a thorough discussion with the patient regarding medical versus surgical management, and after presenting all available surgical options, he opted for a total distal radioulnar joint arthroplasty (TDRUJA). At 3-year follow-up, his wrist is pain-free, has excellent functionality, near-normal motion, and he is highly satisfied.

Literature Review Currently, there are no specific recommendations for surgical management of PDB in the ulna, causing ulnocarpal impaction. While resection of the pathologically enlarged ulnar head (Darrach procedure) and the Suavé-Kapandji (SK) procedure are standard surgical treatment options, a major known disadvantage of these procedures is painful ulnar impingement syndrome. TDRUJA, a relatively new treatment option, provides good long-term outcomes with high patient satisfaction and protects from ulnar impingement.

Clinical Relevance Since recommendations are lacking for surgical management of PDB, we propose that the TDRUJA be considered as an effective surgical option for the management of PDB causing ulnocarpal impaction. Furthermore, this can reduce the incidence of ulnar impingement, especially for patients who have pathologically enlarged ulnas that are prone to impingement.

Keywords

- ► Scheker prosthesis
- semiconstrained linked total distal radioulnar joint arthroplasty
- ulnar impingement syndrome
- Paget's disease of bone
- ► ulnocarpal impaction

Behind osteoporosis, Paget's disease of bone (PDB), is the second most common bone remodeling disease. PDB, also known as osteitis deformans, is characterized by increased bone resorption by osteoclasts, followed by abnormal bone deposition by osteoblasts. This process results in misshapen, sclerotic bone with altered structural integrity. PDB can affect any bone in the body. The affected bone is often increased

in size, making it prone to impaction, pain, and decreased range of motion. It is known to cause bone pain, from the pathologic bone remodeling. Generally, PDB is not associated with arthropathy, which contributes to the intrigue of this particular case. Occasionally, the enlargement of the ulnar bone can cause distal radioulnar joint (DRUJ) dysfunction and can be severe enough to warrant surgery, as was the case in this patient.

¹ Office of Medical Research, University of Nevada, Reno School of Medicine, Reno, Nevada

² Department of Orthopaedic, Spaarne Gasthuis, Hoofddorp, The Netherlands

³ Department of Upper Extremity Surgery, Reno Orthopaedic Clinic, Reno, Nevada

The semiconstrained linked total distal radioulnar joint arthroplasty (TDRUJA) (Aptis; Glenview, KY), popularized by Luis Scheker,² allows near or close to full forearm pronation and supination, with improved grip strength for painful conditions involving the ulnar side of the wrist.³ This report describes our experience caring for a patient with a rare cause of ulnar-sided wrist pain due to ulnocarpal impaction from PDB involving the ulna. To date, there are no reports in the English literature regarding surgical management on ulnar-sided wrist pain related to PDB.

The purpose of this report is to describe a case of successful surgical management of ulnocarpal impaction and DRUJ arthropathy secondary to PDB with semiconstrained linked TDRUJA. Patients with PDB have pathologically enlarged bones. Thus, they are subsequently prone to impingement; in this case, radioulnar impingement. Other procedures, such as the Darrach and Sauvé-Kapandji (SK), are often utilized in the surgical management of ulnocarpal impaction and DRUJ arthropathy. However, these procedures likely would have led to pain from impingement in this particular case. In light of this, TDRUJA remains a viable option when there is a concern for radioulnar impingement-related pain.

Case Report

A 65-year-old right-hand-dominant retired male presented with chronic right ulnar-sided wrist pain of 20-year duration, which became disabling. He had severe pain with activities of daily living and fishing, his most passionate hobby. He also noticed a limited range of motion of his wrist and forearm compared with his nondominant hand. This limited range of motion had been long-standing since his teenage years. However, it never bothered him enough to seek medical attention until recently. He had no history of trauma nor a significant past medical or family history of orthopedic conditions. On physical exam, he had marked wrist asymmetry, notably from the right-sided distal ulnar prominence dorsally with limited, painful ulnar deviation of 5 degree (contralateral 30 degree).

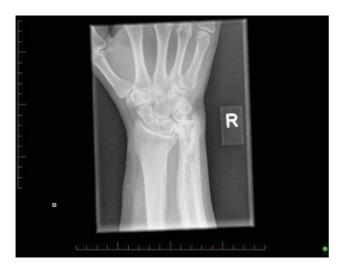

Fig. 1 Plain radiograph of the patient's wrist (*PA view*) at presentation. DRUJ arthropathy and ulnocarpal impaction are best visualized here. DRUJ, distal radioulnar joint; PA, posteroanterior.

Wrist extension, flexion, pronation, and supination all produced pain and crepitation and were restricted to 30, 30, 45, and 10 degree, respectively. His plain radiographs (**Figs. 1–3**) demonstrated severe DRUJ arthropathy and ulnocarpal impaction due to PDB of the ulna. Nonoperative and various surgical treatment options were reviewed in detail with the patient. After discussing the advantages and disadvantages of each, he elected for a TDRUJA (**Figs. 4–5**). He was followed closely during the first 6 months when he had excellent pain relief and improved motion. He was released without restrictions to follow-up annually or as needed for pain. Recently, he was seen for 3-year follow-up, at which he stated he had zero pain, nearnormal motion (**Fig. 6**), and back to successful salmon fishing in Alaska (**Fig. 7**).

Discussion

The novelty of this case lies in the patient's decision to elect for surgical management, rather than medical treatment, of his PDB-induced DRUJ arthropathy. Furthermore, his decision to opt for semiconstrained linked TDRUJA over other surgical options and his excellent clinical outcome, as compared with outcomes after other options reviewed in the literature, are what makes this case unique. PDB by itself is often a painless or mildly painful disease process, consistent with this patient's history of low-grade pain of 20 years' duration without a diagnosis of PDB during this period. In general, bone pain related directly to PDB can be managed medically with bisphosphonates. However, PDB-related arthropathy appears

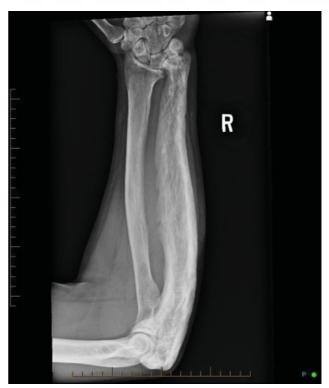

Fig. 2 Plain radiograph of the patient's forearm (*AP view*) at presentation. Demonstration of the patient's Paget's disease of the ulna with severe osseous sclerosis and hypertrophy—characteristic of PDB—seen here. AP, anteroposterior; PDB, Paget's disease of bone.

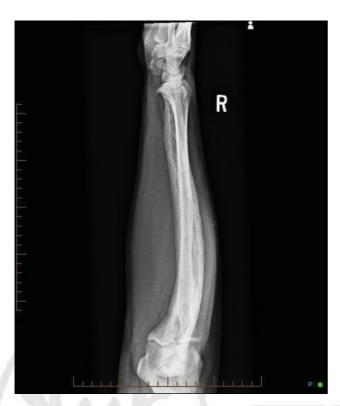

Fig. 3 Plain radiograph of the patient's forearm (*lateral view*) at presentation. Ulnar hypertrophy is appreciated from a different angle in this view.

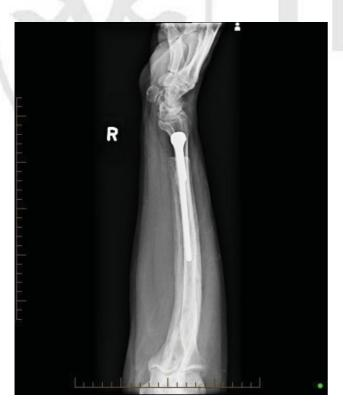

Fig. 5 Plain radiograph demonstrating another view of successful TDRUJA placement (*lateral view*). TDRUJA, total distal radioulnar joint arthroplasty.

to be a more painful condition prompting surgical intervention as demonstrated by this patient's secondary conditions of ulnocarpal impaction and DRUJ arthropathy. Although this

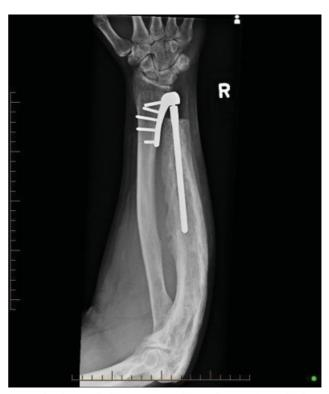

Fig. 4 Plain radiograph which showcases successful semiconstrained DRUJ arthroplasty in this patient (*AP view*). AP, anteroposterior; DRUJ, distal radioulnar joint.

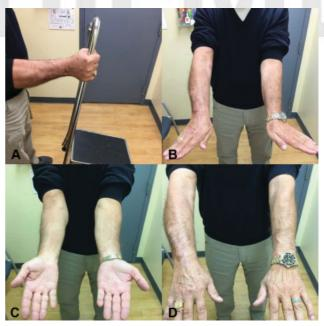

Fig. 6 (A) Two-year follow-up showing satisfactory stress loading. (B) Two-year follow-up demonstrating satisfactory ulnar deviation. (C) Two-year follow-up demonstrating satisfactory supination. (D) Two-year follow-up demonstrating satisfactory pronation.

patient's entire ulna was affected by PDB, his history and physical exam were consistent with pain from these two secondary wrist conditions, which prompted him to elect for surgical rather than medical management.



Fig. 7 The patient successfully fishing in Alaska, just 18 months postoperatively.

Our review of the literature does not provide guidelines for the management of this specific patient with ulnar wrist pathology related to PDB. There is, however, a large body of literature regarding the surgical management of his secondary conditions, particularly in the setting of primary osteoarthritis and rheumatoid arthritis.^{2,3} Traditionally, many surgeons have favored the Darrach or SK salvage procedures to address this type of ulnar wrist arthropathy. Some advantages of these procedures are the potential for long-term good clinical outcomes, including improved forearm range of motion without the need for arthroplasty implants, which could lead to painful loosening or may not be available, particularly in certain parts of the world. The major known disadvantage of the Darrach and SK procedures is the progression of distal ulnar impingement syndrome and instability, which causes significant pain.⁵ Dynamic distal ulnar impingement after a Darrach procedure can be demonstrated radiographically with an ulnar loading stress view (>Fig. 8). To abate this problem, some surgeons prefer primary or secondary Achilles tendon allograft interposition arthroplasty, which has demonstrated fair to good results in certain hands.⁶ Other surgeons have preferred primary or secondary use of the distal ulnar head endoprosthesis DRUJ hemiarthroplasty. These authors, with a relatively large

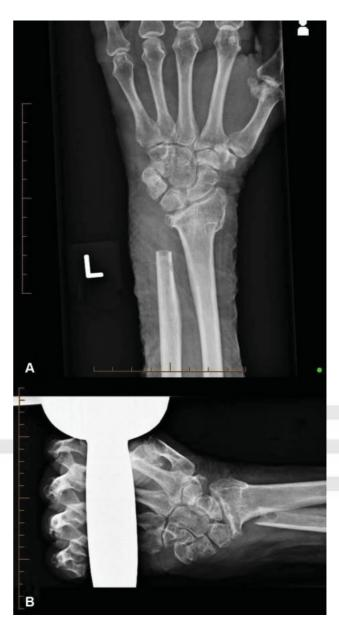

Fig. 8 (A) PA radiograph of the wrist status postulnar head resection, displaying an ulna osteotomy prone to ulnar impingement syndrome. (B) Radiograph stress view demonstrating ulnar impingement syndrome with ulnar loading. PA, posteroanterior.

volume of patients (47 cases from 1998 to 2008), reported a high reoperation rate of 30% during a median 56-month follow-up period. These revisions were due to stem loosening, sigmoid notch erosion, and especially dorsal or volar DRUJ instability related to the incompetence of the distal radioulnar ligaments. The semiconstrained linked TDRUJA has thus been supported by many authors to avoid the complications mentioned above related to the alternative treatments. Although short-term complications of the semiconstrained linked TRDUJA have been documented, there is a substantial body of evidence that long-term outcome and overall patient satisfaction may be better than alternative procedures. Several reports demonstrate long-term follow-up (averaging approximately 5 years) with satisfactory and improved patient subjective outcomes and most importantly, 90 to 100% implant survival. 3,5,9,10

Our patient was presented with all the above-mentioned surgical options, along with the advantages and disadvantages of each. After several preoperative visits, thorough discussion, and his online review of the literature, he elected for the semiconstrained linked TDRUJA. At the 3-year follow-up, he was satisfied with his lack of pain and improved motion, allowing him to return to salmon fishing in Alaska. He stated he would make the same decision again or refer his family for this same procedure.

Note

The work was performed at the Reno Orthopaedic Clinic.

Conflict of Interest None declared.

References

- 1 Ralston SH. Clinical practice. Paget's disease of bone. N Engl J Med 2013;368(07):644-650
- 2 Scheker LR. Implant arthroplasty for the distal radioulnar joint. J Hand Surg Am 2008;33(09):1639–1644

- 3 Kachooei AR, Chase SM, Jupiter JB. Outcome assessment after Aptis distal radioulnar joint (DRUJ) implant arthroplasty. Arch Bone Jt Surg 2014;2(03):180–184
- 4 Grawe B, Heincelman C, Stern P. Functional results of the Darrach procedure: a long-term outcome study. J Hand Surg Am 2012;37 (12):2475–80.e1, 2
- 5 Savvidou C, Murphy E, Mailhot E, Jacob S, Scheker LR. Semiconstrained distal radioulnar joint prosthesis. J Wrist Surg 2013;2 (01):41-48
- 6 Sotereanos DG, Papatheodorou LK, Williams BG. Tendon allograft interposition for failed distal ulnar resection: 2- to 14-year follow-up. J Hand Surg Am 2014;39(03):443-448.e1
- 7 Kakar S, Swann RP, Perry KI, Wood-Wentz CM, Shin AY, Moran SL. Functional and radiographic outcomes following distal ulna implant arthroplasty. J Hand Surg Am 2012;37(07):1364–1371
- 8 Bellevue KD, Thayer MK, Pouliot M, Huang JI, Hanel DP. Complications of semiconstrained distal radioulnar joint arthroplasty. J Hand Surg Am 2018;43(06):566.e1–566.e9
- 9 Kakar S, Fox T, Wagner E, Berger R. Linked distal radioulnar joint arthroplasty: an analysis of the APTIS prosthesis. J Hand Surg Eur Vol 2014;39(07):739–744
- 10 Rampazzo A, Gharb BB, Brock G, Scheker LR. Functional outcomes of the Aptis-Scheker distal radioulnar joint replacement in patients under 40 years old. J Hand Surg Am 2015;40(07):1397–1403.e3

